

International Journal of Medical and Pharmaceutical Case Reports

8(3): 1-6, 2016; Article no.IJMPCR.31352 ISSN: 2394-109X, NLM ID: 101648033



SCIENCEDOMAIN international

www.sciencedomain.org

One Antiresorptive Too Many A Case Report and Clinical Opinion

W. Banks Hinshaw^{1*} and Jennifer P. Schneider²

¹Markle and Hinshaw Gynecology and Harris Regional Hospital, 7190 Ellijay Road, Franklin, NC 28734, USA. ²Arizona Community Physicians, 3052 N Palomino Park Loop, Tucson, AZ 85712, USA.

Authors' contributions

This work was carried out in collaboration between both authors. Author WBH wrote the first draft of the manuscript. Both authors equally managed the analysis of the case and equally contributed to the literature searches. Both authors read and approved the final manuscript.

Article Information

DOI: 10.9734/IJMPCR/2016/31352

(1) Nurhan Cucer, Medical Biology Department, Faculty of Medicine, Erciyes University, Turkey.

Reviewers: (1) Anthony Olasinde, Federal Medical Centre, Owo, Ondo State, Nigeria.

(2) Hiroaki Kijima, Akita University Graduate School of Medicine, Japan.

(3) Luigi Meccariello, Vito Fazzi Hospital, Lecce, Italy.

Complete Peer review History: http://www.sciencedomain.org/review-history/17679

Case Study

Received 31st December 2016 Accepted 13th January 2017 Published 30th January 2017

ABSTRACT

A 70 year old Caucasian female had been prescribed alendronate for osteopenia 4 years earlier. While on an overseas vacation, the day after enjoying an ocean swim, she experienced a sudden displaced fracture of her right femur while walking across a room. This fracture was treated locally with a femoral nail but failed to heal and remained a source of pain. Ten months after the initial fracture, the rod was replaced. Teriparatide subcutaneous injections were begun and resolution of the pain and healing followed. At the end of her 24 month course of teriparatide, she was started on denosumab twice yearly injections for a total of 5 injections. About 6 weeks before the 5th injection, she experience a fall from a standing height, but her X-ray evaluation revealed no fracture. Three months after the injection, the pain increased and additional studies were done, eventually demonstrating an insufficiency fracture of the left femoral shaft. Six weeks later, another plain film still showed an "undisplaced insufficiency fracture" and a femoral nail was placed the next day. Subsequently, she started on a second course of teriparatide which is still ongoing. She has not had any subsequent fractures.

Keywords: Atypical; femur; fracture; antiresorptive; bisphosphonate; alendronate; denosumab.

1. INTRODUCTION

The association between bisphosphonate (BP) treatment and unusual femoral fractures was first recognized in 2003 [1] and published in the general medical literature in 2005 [2]. The rapidly growing number of papers about this association which followed was reviewed by a committee appointed from the leadership of the American Society of Bone and Mineral Research (ASBMR). Summaries of this review were presented in two ASBMR opinion papers published in 2010 [3] and 2014 [4]. The second of these papers provided a consensus definition of the fractures. The fracture(s) must be located from just distal to the lesser trochanter to just proximal to the supracondylar flare. It must have at least 4 of the 5 major features: minimal trauma, lateral cortex origination, substantially transverse orientation, minimally-comminuted incomplete fractures must begin laterally, and may have localized periosteal or endosteal cortical thickening. Minor features of generalized increased cortical thickness of the diaphysis, prodromal symptoms, bilaterality, and delayed healing may be present. These fractures were termed atypical femoral fractures (AFFs). In the 2014 paper, the ASBMR committee stated that "[a]Ithough the task force still holds the opinion that a causal relationship between BPs and AFFs has not been established, evidence for an association has continued to accumulate in the 2 years since the first report was published and is quite robust".

2. PRESENTATION OF THE CASE

A 70 year old Caucasian woman had been prescribed weekly alendronate four years earlier for the DXA diagnosis of osteopenia. The drug label allowed for this use under the title "prevention of osteoporosis". She was on a vacation with friends outside the continental United States. On the day following arrival, she was able to swim with the dolphins at an aquarium. On the third day, she was walking in a room in her rented apartment when her right leg suddenly collapsed and she fell to the floor. A diagnosis of fractured left femoral shaft was made and she underwent an orthopedic repair in a local hospital. After 4 weeks of rehabilitation she was able to return home. However, pain and disability persisted and 10 months after the fracture, she underwent surgical revision of the left femoral repair with replacement of an intramedulary nail. She was started on daily teriparatide subcutaneous 20 mcg doses and completed a 24-month course without further incidence.

Thereafter she consulted an osteoporosis specialty clinic and was advised to begin denosumab 60mg subcutaneous injections twice yearly, presumably for preservation of her anabolic gains. About 3 months after the 4th injection, she fell from a standing height, incurring a periorbital ecchymosis and some left hip pain. She was evaluated by a plain film of her left hip at that time. The film (Fig. 1) shows possible femoral shaft cortical thickening but no evidence of pelvic or proximal femur fracture. This radiograph was compared to the next report 3 months later and the absence of any fracture in the post-fall study was confirmed.

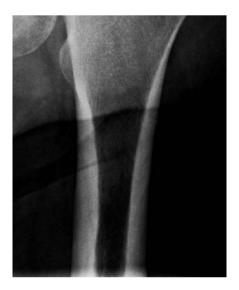

Fig. 1. Subtrochanteric femur after the fall

The fifth denosumab injection was given on schedule about 3 months later. At that time, note was taken of the fact that her DXA was "stable", not "statistically different" compared to a DXA from a year earlier. The MD-densitometrist consulted stated the "left femoral neck T-score of -2.7 represents a BMD of 0.546 g/cm² which is 64% of the young-adult mean and in the osteopenic [sic] range". It seems worth noting that at this time the total hip T-score was -0.3 and had been in the normal range for at least 5 years. The patient recalls that at that time she

was still having some pain in her left hip but she continued a prescribed program of exercise. Three months later the pain became greater and she sought further evaluation. Fig. 2 shows a slightly magnified portion of the plain film made at that time. The radiologist commented on a "suggestion of a slight break in the cortex at the superior lateral aspect of the left femoral head/neck" and recommended a CT scan for further evaluation. The CT report said "There is no boney abnormality to suggest a displaced fracture" and attributed the plain film issue to a small osteophyte at the" lateral superior portion of the femoral head". In fact the plain film does show a break in the cortex of the lateral femoral shaft below the lesser trochanter which is measurable on a high-resolution image as 115.4 mm below the top of the greater trochanter (Figs.2, 2a). This fracture was missed, but it is relatively easy to discern when, in retrospect, it is compared to a film taken 3 months later when the fracture had progressed to a nearly fullthickness insufficiency fracture meeting the ASBMR definition at the same location (Figs. 3. 3a). This fracture would be classified in the AO/OTA nomenclature as 32-A3.1. However, due to the persistence of pain after Fig 2 was assessed and the negative CT reported, another image was obtained by MRI 3 days later and reported by the radiologist as "acute nondisplaced fracture at the posterior aspect of the proximal femoral shaft with marrow edema and adjacent muscular edema". This radiology report offered no further recommendation. For some reason, conservative care must have been elected as the next imaging was a plain film six weeks later reporting that "a non-displaced stress fracture is seen through the left proximal femur lying 4.7 cm below the lesser tuberosity". This is the image shown as Fig. 3 and 3a. Fig. 3 confirms that the fracture was the same as that which appeared on the earlier X-ray at 115.4. mm below the top of the greater trochanter as a very faint break in the lateral cortex.

The next day an intramedullary nail was placed and the patient had an uneventful recovery. However, because of concerns about the persistence of the antiresorptive effects of her bisphosphonate medication, her doctors the recommended beginning denosumab treatment again. The patient declined this option but began a second course of teriparatide about 6 months after her last femur fracture based on the argument that she was "still fracturing". She continues on that medication at the time of this publication.

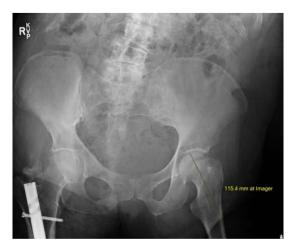

Fig. 2. Pelvis 3 months after the 5th denosumab injection

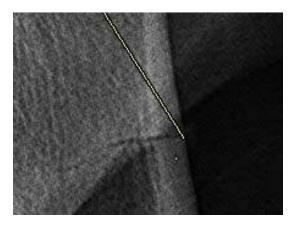

Fig. 2a. Magnified view of subtrochanteric femur in Fig. 2

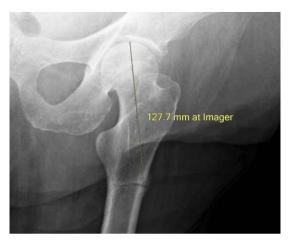

Fig. 3. Subtrochantic left femur 3 months after Fig. 2

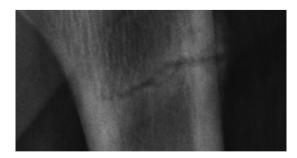

Fig. 3a. Magnified view of subtrocantic femur in Fig. 3

3. DISCUSSION

The authors have participated for years in an international support group which was organized and led by Jennifer Schneider because of her early recognition [5] of what became known as the AFF. In 2012, we published a summary of 81 long-term histories of patients with AFFs who were members of the group [6]. The present membership exceeds 200. The mechanism of action whereby the bisphosphonate medications may predispose the femur to fracture is a matter of conjecture, debate, and contention. Perhaps the most persuasive theory has been derived from the general engineering principles of the strength of materials [7]. In any case, reports of the AFF have continued to accumulate. To these have been added reports of fractures, morphologically similar to the AFFs except in location, of bones other than the femur [8]. Our experience with these cases leads us to recite several of our guiding principles, many of which have been voiced by other clinicians.

Patients who are taking the strong antiresorptive drugs alendronate, risedronate, ibandronate, zoledronic acid, and denosumab who complain of pain in the thigh, hip, knee, or back should have evaluation of the femur on the symptomatic side by MRI. The use of plain film radiographs has proved inadequate for this purpose [9,10]. Individuals with prostheses which preclude the use of MRI may be evaluated by isotopic bone scan.

Patients who have sustained an AFF who then develop contralateral symptoms should be assumed to have sustained another AFF until proven otherwise. Again we emphasize that plain film radiographs are inadequate to exclude a second AFF.

The half-life estimate of the persistence of bisphosphonates in cortical bone has been

calculated to be as long as 40 years [11]. Children given IV pamidronate for osteogenesis imperfecta have measurable renal excretion of the drug for up to 8 years after medication had been discontinued [12]. Once a bisphosphonateassociated fracture has been diagnosed, strong antiresorptive drugs should not be prescribed, as illustrated in the present case. It has been pointed out [13] that some 90% or more of patients treated in some of the so-called osteoporosis centers would have been excluded from osteoporosis clinical trials. Both the bisphosphonates [14] and denosumab [15] carry USFDA-approved warnings about atypical fractures. Surely a person with a prior AFF would not have been considered for a trial of denosumab.

Atypical femoral fractures were documented in the denosumab pivotal trials, which were completed before the drug was given to the present patient [16]. Furthermore, on this industry-sponsored website about the trial, the followed recommendation is made: "During Prolia treatment, patients should be advised to report new or unusual thigh, hip, or groin pain. Any patient who presents with thigh or groin pain should be evaluated to rule out an incomplete femur fracture. Interruption of Prolia therapy should be considered, pending a risk/benefit assessment, on an individual basis [our emphasis]." Had this recommendation been followed, the second AFF in this patient might have been avoided. These fractures have also subsequently been reported in person who never took bisphosphonates.

4. CONCLUSIONS

The second fracture this patient incurred meets the precise ASBMR AFF definition, as it resulted from minimal trauma, was located on the femoral shaft below the lesser trochanter, progressed transversely in a medial direction over time, and was not comminuted. A very small zone of localized cortical hypertrophy can be appreciated in Fig. 3a. There was some generalized cortical thickening appreciated in the earlier radiographs and a history of several months of prodromal symptoms. Thus the fracture meets all five of the ASBMR major requirements and at least two of the minor ones. Thus the second fracture was an AFF associated with denosumab, an association which has been reported elsewhere [17,18] as well as in the pivotal trial.

We believe the lessons learned from the case suggest several valuable precautions which should not be ignored in the management of osteoporosis.

On October 13, 2010, the USFDA issued a Drug Safety Communication [19] which effectively summarized these lessons exemplified by this case. Testimony by Jennifer P. Schneider on May 24, 2010 helped prompt this FDA action. We note that this Communication, a portion of which is quoted below, was released at approximately the time that our patient suffered her first AFF.

- "Evaluate any patient who presents with new thigh or groin pain to rule out a femoral fracture.
- Discontinue potent antiresorptive medications (including bisphosphonates) in patients who have evidence of a femoral shaft fracture."

CONSENT

The authors were originally contacted by the patient requesting information about her fractures. The patient voluntarily and without emolument provided her history and medical records which were used in the preparation of the manuscript and signed a release permitting us to use this information for an anonymous case history.

ETHICAL APPROVAL

It is not applicable.

COMPETING INTERESTS

Author WBH has provided expert testimony in bisphosphonate civil litigation. Author JPS declares that she has no competing interest.

REFERENCES

- Odvina CV, Rao DS, Pak CYC, Maalouf N, Zerwekh JE. Adynamic bone disease during bisphosphonate therapy: Should we be concerned? American Society of Bone and Mineral Research Annual Meeting, Presentation number SU344; 2003.
- Odvina CV, Zerwekh JE, Rao DS, Maalouf N, Gottschalk FA, Pak CYC. Severely suppressed bone turnover: A potential complication of alendronate therapy. J Clin Endocrinol Metab. 2006;90(3):1294– 1301.

- 3. Shane E, Burr D, Ebeling PR, Abrahamsen B, Adler RA, Brown TD, et al. Atypical subtrochanteric and diaphyseal femoral fractures: Report of a task force of the American Society for Bone and Mineral Research. J Bone Miner Res. 2010;25(11):2267–94.
- 4. Shane E, Burr D, Abrahamsen B, Adler RA, Brown TD, Cheung A, et al. Atypical subtrochanteric and diaphyseal femoral fractures: Second report of a task force of the American Society for Bone and Mineral Research. J Bone Miner Res. 2014;29(1):1-23.
- 5. Schneider JP. Should bisphosphonates be continued indefinitely? An unusual fracture in a healthy woman on long-term alendronate. Geriatr. 2006;61(1):31-33.
- 6. Schneider JP, Hinshaw WB, Su C, Solow PJ. Atypical femur fractures: 81 individual personal histories. J Clin Endocrinol Metab. 2012;97(12):4324-28.
- 7. Ettinger B, Burr DB, Ritchie RO. Proposed pathogenesis for atypical femoral fractures: Lessons from material research. J Bone Miner Res. 2013;55(2):495-500.
- 8. Cecchetti S, Soubrier M, Grobost V, Malochet-Guinamand S. Atypical insufficiency fractures associated with long-term bisphosphonate therapy: 3 Case Reports. J Bone Biol Osteopor. 2015;1(1):34-40.
- 9. Sholnikova J, Flynn J, Choong P. Burden of bisphosphonate-associated femoral factures. ANZ J Surg. 2013;83:175-81.
- La Rocca Viera R, Rosenberg ZS, Allison MB, Im SA, Babb J, Peck V. Frequency of incomplete atypical femoral fractures in asymptomatic patients on long-term bisphosphonate therapy. Am J Roent. 2012;198:1144-51.
- 11. Porras AG, Holland SD, Gertz BJ. Pharmacokinetics of alendronate. Clin Pharmacokinet. 1999;36(5):315-28.
- Papapoulos SE, Cremers S. Prolonged bisphosphonate release after treatment in children. N Eng J Med. 2007;356(10): 1075-76.
- 13. Watts NB, Lewiecki M, Bonnick SL, Laster AJ, Binkley N, Blank RD, et al. Clinical value of monitoring BMD in patients treated with bisphosphonates for osteoporosis. J Bone Miner Res. 2009;24(10):1643-46.

- See the Reclast label including the Medication Guide rev. 4; 2013.
 Available: http://www.accessdata.fda.gov/drugsatfda docs/label/2013/021817s015lbl.pdf
- See the Prolia label.
 Available: http://accessdata.fda.gov/drugsat-fda-docs/label/2011/125320s5s61b1.pdf
- See the manufacturer's advisory after the Phase 3 trial.
 Available: http://proliahcp.com/why-prolia/phase-3-trial/
- Khow KSF, Yong KY. Atypical femoral fractures with denosumab. J Bone Miner Metab. Published on-line 05 July 2014. DOI: 10.1007/s00774-014-0606-6
- Thompson RN, Armstrong CL, Heyburn G. Bilateral atypical femoral fractures in a patient prescribed denosumab – A case report. Bone. 2014;61:44-47. DOI:http://dx.doi.org/10.1016/j.bone.2013. 12.027
- FDA Communication.
 Available:www.fda.gov/Drugs/DrugSafety/ucm229009.htm

© 2016 Hinshaw and Schneider; This is an Open Access article distributed under the terms of the Creative Commons Attribution License (http://creativecommons.org/licenses/by/4.0), which permits unrestricted use, distribution, and reproduction in any medium, provided the original work is properly cited.

Peer-review history:
The peer review history for this paper can be accessed here:
http://sciencedomain.org/review-history/17679